

For entire Editorial Board visit: www.clinicalimagingscience.org/editorialboard.asp

www.clinicalimagingscience.org

CASE REPORT

Carcinoma en Cuirasse from Recurrent Breast Cancer seen on FDG-PET/CT

Aung Zaw Win, Carina Mari Aparici¹

Department of Radiology, San Francisco VA Medical Center, ¹Department of Radiology, University California San Francisco, San Francisco, California, USA

Address for correspondence:

Dr. Aung Zaw Win, San Francisco VA Medical Center, 4150 Clement Street, San Francisco, California - 94121, USA. E-mail: aungzwin@gmail.com



Received : 17-05-2015 **Accepted** : 20-06-2015 **Published** : 29-06-2015

ABSTRACT

Our patient was a 36-year-old female diagnosed with Grade II ER+/PR-/Her-2 – ductal carcinoma *in situ* (DCIS) in the left breast. She underwent left lumpectomy and received treatment with tamoxifen and radiotherapy. Three years later, she presented with multiple diffused skin nodules on the chest and upper left arm. 18F-fluorodeoxyglucose-positron emission tomography/computed tomography (FDG-PET/CT) exam showed widespread metastasis in the chest, upper left arm, left axillary lymph nodes, and left suprascapular muscle. FDG-PET/CT imaging of breast carcinoma en cuirasse is very rare. FDG-PET/CT is useful in detecting recurrent breast cancer.

Key words: Breast cancer, carcinoma en cuirasse, FDG-PET/CT, metastasis

INTRODUCTION

The major sites of breast cancer metastasis in decreasing prevalence are the lungs, bone, liver, adrenal, and brain. Cutaneous metastasis from internal malignancies is rare with a reported incidence between 0.7% and 9% and it may be a sign of cancer recurrence. Skin metastases from breast cancer have many forms: Telangiectatic carcinomas, erysipeloid carcinomas, "en cuirasse" carcinomas, alopecia neoplastica, and a zosteriform type. Carcinoma en cuirasse is very rare and occurs in only 3% of cutaneous metastasis cases. Carcinoma en cuirasse is caused by lymphatic spread. Carcinoma en cuirasse is described as small, multiple erythematous nodules which can enlarge and coalesce to form plaques. Table 18F-fluorodeoxyglucose-positron emission tomography/computed tomography (FDG-PET/CT) can scan the whole

Access this article online	
Quick Response Code:	Website:
国政策等》回 688年200年7	www.clinicalimagingscience.org
	DOI: 10.4103/2156-7514.159456

body for metastases in one exam, whereas serial CTs are required to accomplish the same task.

CASE REPORT

The patient was a 36-year-old female who presented with pain under the left arm. The ultrasound revealed a 2.5 cm irregular mass in the upper outer quadrant of the left breast and a subsequent mammogram showed an asymmetric density in the same region. Left lumpectomy removed a 4.9 cm mass and pathology confirmed it as ER+/PR-/Her-2- intermediate-grade ductal carcinoma *in situ* (DCIS) with positive margins. Left breast re-excision was done and there was no evidence of residual disease. Sentinel lymph node biopsy was negative and FDG-PET/CT showed only postsurgical changes [Figure 1]. She was

This is an open access article distributed under the terms of the Creative Commons Attribution-NonCommercial-ShareAlike 3.0 License, which allows others to remix, tweak, and build upon the work non-commercially, as long as the author is credited and the new creations are licensed under the identical terms.

For reprints contact: reprints@medknow.com

How to cite this article: Win AZ, Aparici CM. Carcinoma en Cuirasse from Recurrent Breast Cancer seen on FDG-PET/CT. J Clin Imaging Sci 2015;5:35.

Available FREE in open access from: http://www.clinicalimagingscience.org/text.asp?2015/5/1/35/159456

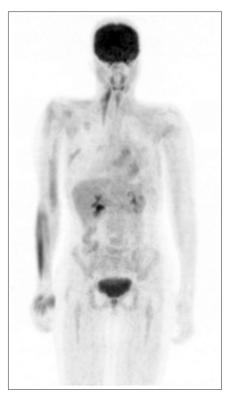

Figure 1: 36-year-old female presented with pain under the left arm and was diagnosed with intermediate-grade DCIS. FDG-PET/CT Maximum Intensity Projection (MIP) image shows only postsurgical changes with no evidence of residual or metastatic disease.

then treated with tamoxifen and radiotherapy. About 3 years later, the patient presented with multiple skin nodules on the chest and upper left arm. FDG-PET/CT revealed extensive metastatic disease involving left axillary lymph nodes, left suprascapular muscle, chest, and left upper arm [Figure 2a–c]. Biopsies were done on the chest, left suprascapular muscle, and left axillary lymph nodes and they showed poorly differentiated ER+/PR-/Her-2-adenocarcinoma. She was experiencing progressive pain and weakness in the left upper extremity.

DISCUSSION

FDG-PET imaging of breast carcinoma en cuirasse is very rare. This is the first case to show FDG-PET/CT images of suprascapular muscle metastasis from breast cancer. Skeletal muscle is an unusual site for breast cancer metastasis and it occurs by the hematogenous route. [4] The chest is the most common site of cutaneous metastasis. [1] Abdomen, back, and upper extremities are less common sites of skin metastasis. [5] In our patient, cutaneous metastasis occurred in the chest and left upper extremity. Our patient was first diagnosed with breast cancer at the age of 36 and breast cancer in this age group is very rare. [6] Young age (less than 40 years) is an independent predictor of tumor recurrence following breast-conserving surgery. [6]

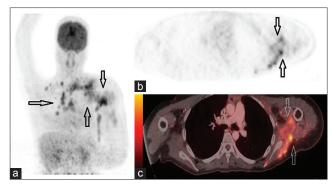

Figure 2: 36-year-old female presented with pain under the left arm and multiple skin lesions 3 years after surgery for DCIS. (a) FDG-PET/CT Maximum Intensity Projection (MIP) image shows cutaneous metastases (arrows) on the chest and left upper extremity. (b) PET and (c) hybrid PET/CT images, axial view show breast cancer infiltration in the left suprascapular muscle and left axillary lymph nodes (arrows) (SUV 7.09).

Our patient had lumpectomy in the left breast and the cancer recurred 3 years after the surgery. According to the biopsy report, she had ER+/PR-/Her-2- ductal carcinoma. Interestingly, younger patients with ER +ve tumors have a poorer disease-free survival than those with ER -ve tumors.^[7]

Ultrasound (US) and CT mostly focus on the size of the lymph nodes, while FDG-PET/CT looks at the biological activity of tumors. Intramuscular hot spots on PET/CT scans should be considered as a sign of metastasis, even in the absence of abnormalities on CT scans. [8] It is difficult to detect skeletal muscle metastasis with the generally used CT scans. [8] In the present case, the extent of breast cancer recurrence was clearly demonstrated by the PET/CT exam. FDG-PET/CT has 93% sensitivity and 100% specificity in detecting breast cancer recurrence. [4] Aukema et al., even suggested that PET/CT can replace conventional imaging in patients with breast cancer recurrence. [9]

CONCLUSION

PET scanning can reveal unexpected sites of metastasis. This case has demonstrated that FDG-PET/CT is useful in demonstrating the extent of breast cancer recurrence. Skin lesions in a patient with history of breast cancer should raise the suspicion of cancer recurrence.

Financial support and sponsorship

Conflict of interest

There are no conflict of interest.

REFERENCES

- Vano-Galvan S, Moreno-Martin P, Salguero I, Jaen P. Cutaneous metastases of breast carcinoma: A case report. Cases J 2009;2:71.
- 2. Prabhu S, Pai SB, Handattu S, Kudur MH, Vasanth V. Cutaneous

- metastases from carcinoma breast: The common and the rare. Indian J Dermatol Venereol Leprol 2009;75:499-502.
- Nava G, Greer K, Patterson J, Lin KY. Metastatic cutaneous breast carcinoma: A case report and review of the literature. Can J Plast Surg 2009;17:25-7.
- Dirisamer A, Halpern BS, Flöry D, Wolf F, Beheshti M, Mayerhoefer ME, et al. Integrated contrast-enhanced diagnostic whole-body PET/CT as a first-line restaging modality in patients with suspected metastatic recurrence of breast cancer. Eur J Radiol 2010;73:294-9.
- Müller CS, Körner R, Takacs FZ, Solomayer EF, Vogt T, Pfoehler C. Metastatic breast carcinoma mimicking a sebaceous gland neoplasm: A case report. J Med Case Rep 2011;5:428.
- 6. Nederend J, Duijm LE, Louwman MW, Roumen RM, Jansen FH,

- Voogd AC. Trends in surgery for screen-detected and interval breast cancers in a national screening programme. Br J Surg 2014:101:949-58.
- Yenidunya S, Bayrak R, Haltas H. Predictive value of pathological and immunohistochemical parameters for axillary lymph node metastasis in breast carcinoma. Diagn Pathol 2011;6:18.
- Kim YW, Seo KJ, Lee SL, Kwon KW, Hur J, An HJ, et al. Skeletal muscle metastases from breast cancer: Two case reports. J Breast Cancer 2013;16:117-21.
- Aukema TS, Rutgers EJ, Vogel WV, Teertstra HJ, Oldenburg HS, Vrancken Peeters MT, et al. The role of FDG PET/CT in patients with locoregional breast cancer recurrence: A comparison to conventional imaging techniques. Eur J Surg Oncol 2010;36:387-92.